



(a)



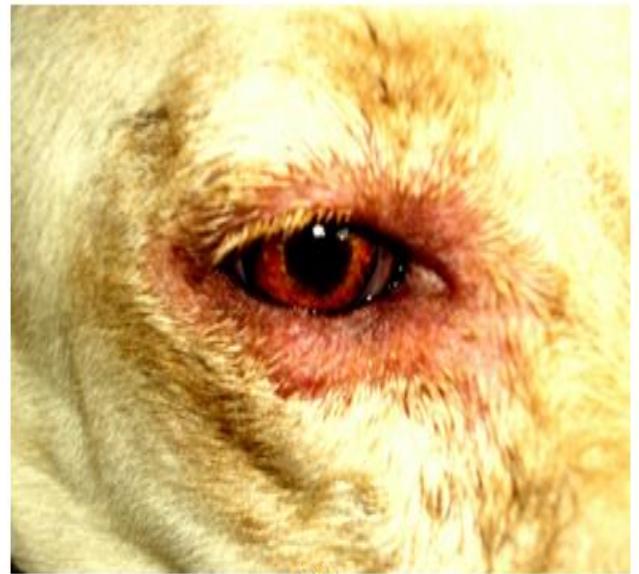

(b)



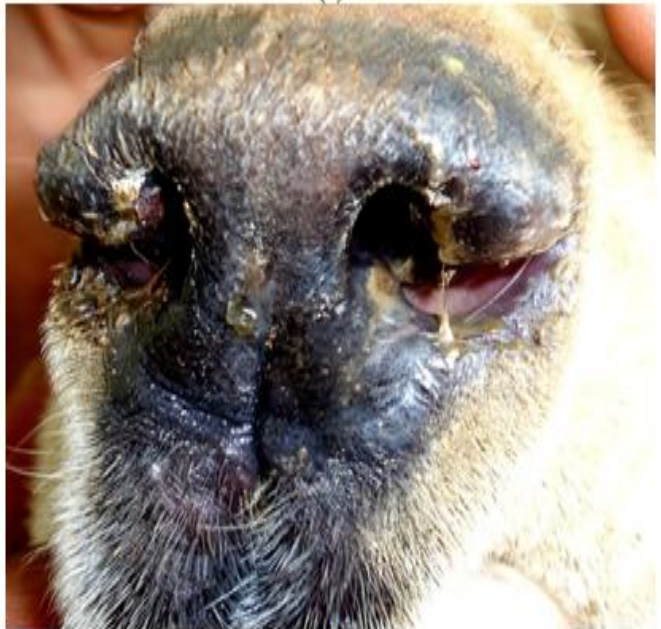

(c)



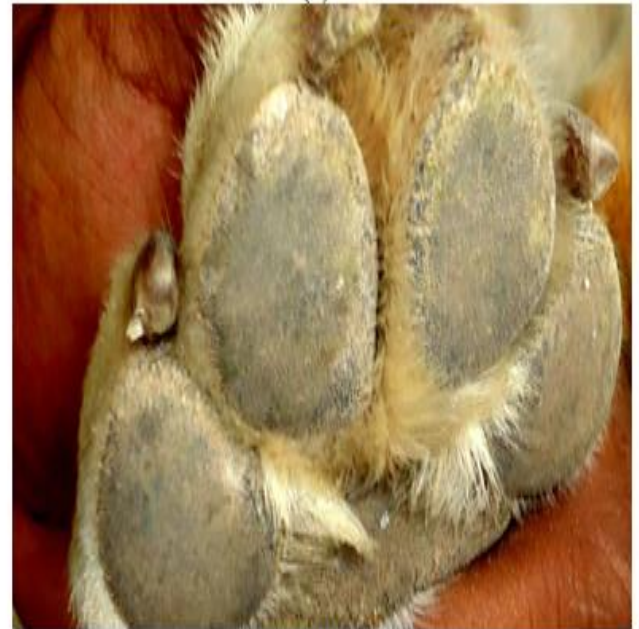

(d)

**Figure 1: (a) Serous ocular discharge, (b) Blepharitis along with cloudiness of eye, (c) Scanty nasal discharge (d) Hyper keratinization of Pads in dog suffering from nervous form of canine distemper.**

**A**



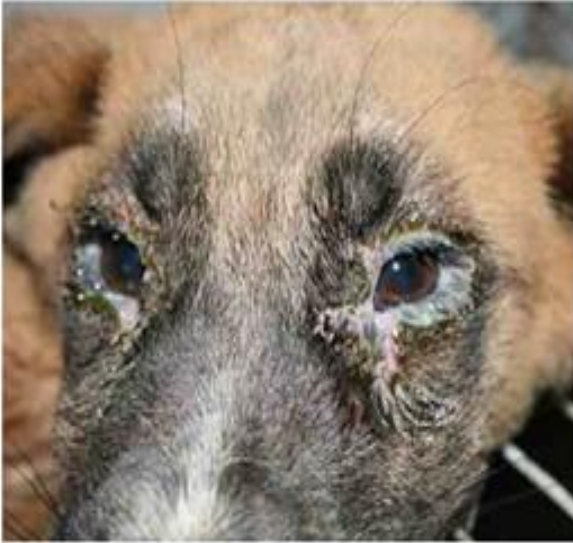

**B**



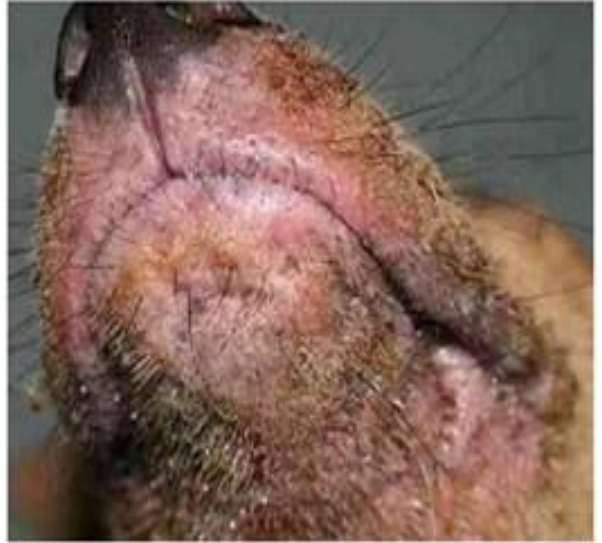

**C**



**D**

